

unselective injection. In one patient the coronaries could only be displayed unselectively via aortography. No intervention was necessary in neither of these patients.

In our case no coronary intervention was needed but angioplasty and stenting could be necessary and has been described in patients with an implanted CoreValve®. In the first successful published case,⁶ a two-vessel angioplasty and stenting of the left anterior descending and circumflex arteries was done using a standard 6Fr JL4 Launcher® guiding catheter (Medtronic Inc., MN USA) and in other two patients even with post-CABG conventional catheters were also used.⁷ Other reported cases needed unconventional catheters, or in a case of an “imprisoned” ostium by the valve structure, a “mother-and-son” or “proboscis” technique was utilized with a Heartrail® 5Fr catheter (Terumo Interventional Systems) through a 7Fr JF4 guiding catheter to cross through the struts, and the angioplasty was successfully done.⁸

The presence of significant coronary lesions documented at the time of a TAVI procedure, can be treated in the same session in particular with the Edwards Sapien®-type infra-coronary systems,^{3,9} even in patients with left main proximal obstructions.¹⁰ The feasibility of doing dual valvular and coronary intervention in the same session, using a Corevalve® system will be clarified in the ongoing SURTAVI and ACTIVATION trials.

Coronary angiography and angioplasty will be required in a growing number of patients with the self-expandable CoreValve® or other percutaneous aortic prosthesis in the near future. As in this case the procedure could be done through the prosthetic struts without any complications, but the interventional cardiologist should be aware that different catheter shapes or other maneuvers can sometimes be necessary because of obstruction or imprisoning of the coronary access.

Bibliografía

1. Osnabrugge HLJ, Mylotte D, Head SJ, et al. Aortic stenosis in the elderly. Disease prevalence and number of candidates for transcatheter aortic valve replacement. A meta-analysis and modeling study. *J Am Coll Cardiol.* 2013;62:1002–12.
2. Paradis JM, Fried J, Nazif T, et al. Aortic stenosis and coronary artery disease: what do we know? What don't we know? A comprehensive review of the literature with proposed treatment algorithms. *Eur Heart J.* 2014;35:2069–82.
3. Siontis GCM, Praz F, Pilgrim T, et al. Transcatheter aortic valve implantation vs. surgical aortic valve replacement for treatment of severe aortic stenosis: a meta-analysis of randomized trials. *Eur Heart J.* 2016:37.

4. Transcatheter Valve Therapy Registry (TVT). From the Society of Thoracic Surgeons and the American College of Cardiology (STS/ACC). Medtronic Newsroom. San Francisco October 12, 2015. www.newsroom.medtronic.com.
5. Blumenstein J, Kim WK, Liebetrau C, et al. Challenges of coronary angiography and intervention in patients previously treated by TAVI. *Clin Res Cardiol.* 2015;104:632–9.
6. Geist V, Sherif MA, Khattab MA. Successful percutaneous coronary intervention after implantation of a CoreValve percutaneous aortic valve. *Catheter Cardiovasc Interv.* 2009;73:61–7.
7. López-Otero D, Trillo-Nouche R, González-Juanatey JR, et al. Percutaneous coronary intervention in a patient with a CoreValve prosthesis. *Rev Esp Cardiol.* 2010;63:1100–9.
8. Mancone M, Pennacchi M, Sardella G. Percutaneous coronary intervention in TAVI: the proboscis catheter. *Catheter Cardiovasc Interv.* 2013;82:E926–8.
9. Vahl TP, Kodali SK, Leon MB. Transcatheter aortic valve replacement 2016: a moone M, Pennacchi M, Sardella G. Percutaneous coronary intervention in TAVI: the proboscis catheter. *Catheter Cardiovasc Interv.* 2013;82:E926–8.
9. Vahl TP, Kodali SK, Leon MB. Transcatheter aortic valve replacement 2016: a modern-day through a looking glass adventure. *J Am Coll Cardiol.* 2016;67:1472–87.
10. Chakravarti T, Sharma R, Abramowitz Y, et al. Outcomes in patients with transcatheter aortic valve replacement and left main stenting: the TAVR-LM Registry. *J Am Coll Cardiol.* 2015;67:951–60.

Xavier Escudero^{a,b,*}, Mauricio López-Meneses^{a,b,c},
Patricio Ortiz-Fernández^{a,b,c}, Emma Miranda-Malpica^a,
Liliana Crespo-Serje^a

^a Grupo CARDIOSUR, Hospital Médica Sur, Ciudad de México, Mexico

^b CARDICA Instituto Cardiovascular Cuernavaca, Cuernavaca, Morelos, Mexico

^c Cardiología Adultos, Instituto Nacional de Cardiología Dr. Ignacio Chávez, Ciudad de México, Mexico

* Corresponding author at: Puente de Piedra No. 150-721, Colonia Toriello Guerra, Delegación Tlalpan, C.P. 14050, Ciudad de México, Mexico.
E-mail address: xescudero@prodigy.net.mx (X. Escudero).

<http://dx.doi.org/10.1016/j.acmx.2016.12.001>

1405-9940

© 2016 Instituto Nacional de Cardiología Ignacio Chávez. Published by Masson Doyma México S.A. This is an open access article under the CC BY-NC-ND license (<http://creativecommons.org/licenses/by-nc-nd/4.0/>).

Rheumatoid arthritis: A case of multivalvular heart disease



Artritis reumatoide: un caso de enfermedad cardíaca multivalvular

Rheumatoid arthritis (RA) is a common chronic, autoimmune disorder, that affects several tissues and organs, principally

synovial joints. RA can damage virtually any extraarticular tissue due to a systemic proinflammatory state.¹ The prevalence of RA is of 0.5–1.0% in industrialized countries,² Pelaez-Ballestas et al.³ found a prevalence of 0.7–2.8% in Mexican patients. Rheumatoid nodules present as a local swelling or tissue lump, which occurs almost exclusively in association with RA. Nodules are seen in the heart and usually they are asymptomatic and rarely need surgical intervention.⁴ Cardiovascular disease is considered an

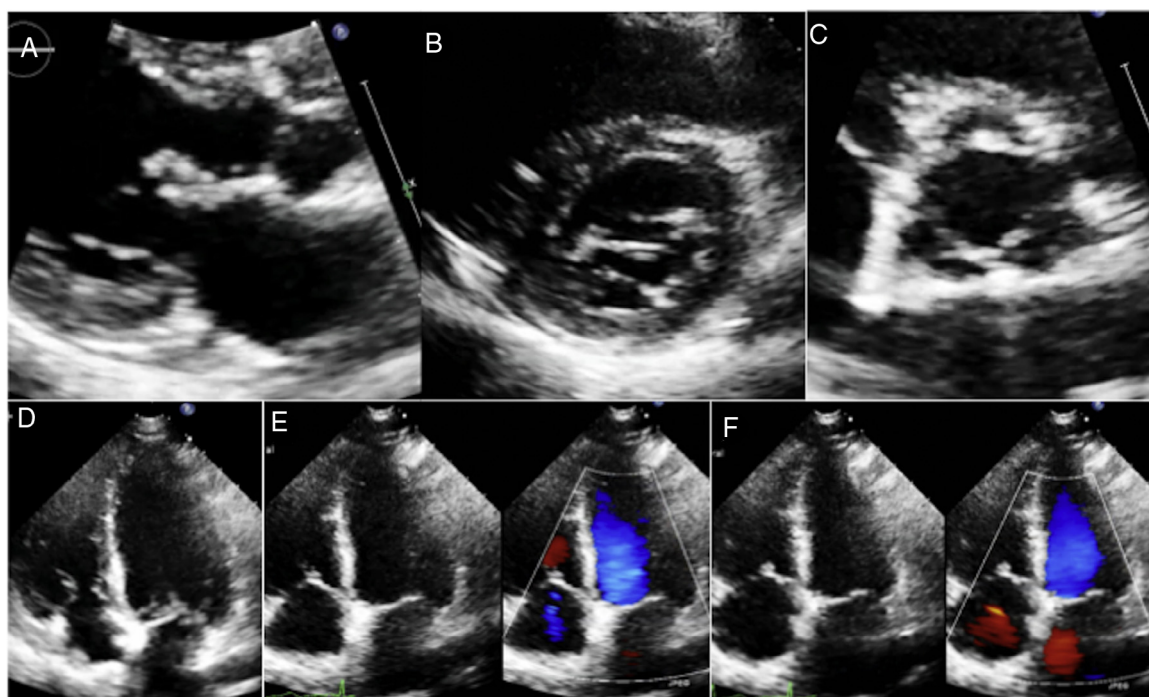

Figure 1 Transthoracic bidimensional echocardiographic study with nodular thickening in subvalvular apparatus and mitral valve leaflet (A,B), aortic valve (C) and tricuspid valve (D,E). Mild tricuspid regurgitation was found with color flow (E,F).

extraarticular manifestation and a major predictor of poor prognosis, but the excess mortality is due largely to ischemic heart disease and stroke.⁵ Clinically significant valvular disease attributable to RA appears to be uncommon. Echocardiography is a very important tool in detecting even minor cardiac muscle, valvular and pericardial involvement, also in asymptomatic individuals.^{4,6}

The aim of this study is to present a case of a woman in the sixth decade of life with multivalvular nodules most marked on the right side of the heart.

MLG is a female 58 years old with a history of rheumatoid arthritis diagnosed in December 2011 based on elevated rheumatoid factor, erythrocyte sedimentation rate and C-reactive protein, the presence of anticyclic citrullinated

peptide antibody (anti-CCP), and bony erosions in the hands. She initially received treatment with immunosuppressors (methotrexate) and later with biological (abatacept) therapy with improvement and remission of the disease. She presented to the emergency room of our institution with a 3 weeks-history of a progressive dyspnea from great to moderate efforts, palpitations, fever (38.8 °C), malaise, dry cough and headache. On examination, she was tachycardic (HR: 101/min), with oxygen desaturation (PO₂ = 70%) and had bibasilar lung rales. The laboratory analysis showed leukocytosis ($21.4 \times 10^3/m^3$) and mild anemia (Hb - 12.7 g/dL and Htc - 40%). Blood cultures were negative. The chest computed tomography showed areas of bilateral alveolar occupation in relation to acute inflammatory

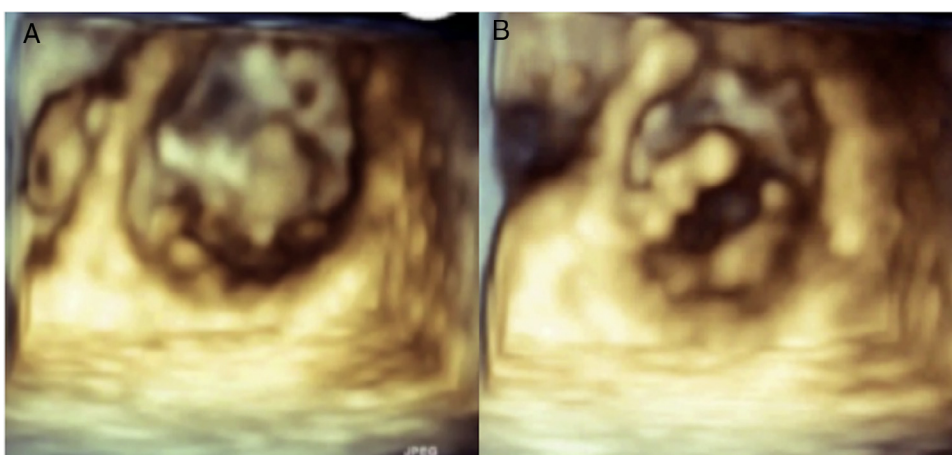

Figure 2 Transthoracic three-dimensional image of ventricular view of mitral valve in systole (A) and diastole (B), showing nodular thickening in both leaflets.

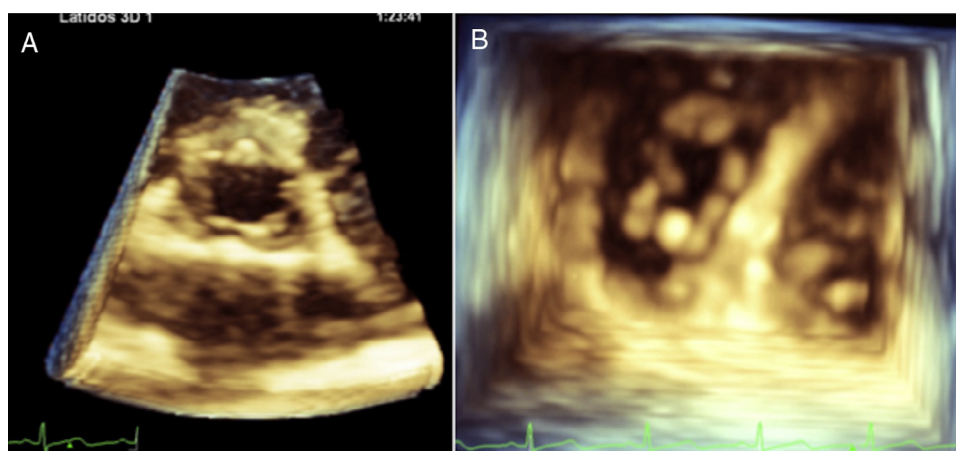

Figure 3 Transthoracic three-dimensional echocardiogram of the aortic valve with small nodules in the edges (A). Transthoracic three-dimensional ventricular view of the tricuspid valve in diastole, showing prominent nodules in their cusps (B).

process without pleural effusion. The transthoracic bidimensional (Fig. 1A–F) and three-dimensional echocardiogram revealed nodular thickening on the both mitral leaflets and in the subvalvular apparatus of the mitral valve without mitral regurgitation (Fig. 2A and B), small nodules in the aortic leaflets (Fig. 3A and prominent nodules on the tricuspid valve with mild tricuspid regurgitation (Fig. 3B), mild pulmonary hypertension, left ventricular diastolic dysfunction type I and normal left ventricular systolic function. The patient was treated with intravenous steroids and broad spectrum antibiotics with clinical improvement, but without changes in the valvular lesions. Actually she is in NYHA functional class I and the chest radiograph after the resolution of infectious process showed interstitial lung bilateral thickening and reticulonodular parahilar and basal pattern, the left cardiac profile is abnormal and the aorta unrolled (Fig. 4).

Among those extra-articular features of RA are cardiovascular diseases, including pericarditis, myocardial disease, coronary vasculitis, diastolic dysfunction, accelerated atherosclerotic disease and valvular lesions.⁷ In the literature the prevalence of RA valvular heart disease varies from 3% to 70%.⁸ Valvular lesions in RA result from non specific inflammatory process in the valvular base followed by fibrosis and, sometimes, calcification. Rheumatoid granulomata are more specific findings that can be found within cusps causing valvular insufficiency.⁸ In a study of 184 patients with RA, the valvular lesions were monovalvar and the aortic valve was the most affected.⁴ In comparison to this study, our case is very rare, because it had multi-valvular cardiac nodules, small in aortic valve, of moderate size in mitral leaflets with involvement of mitral apparatus and more prominent in tricuspid valve.

However, at least 3 reasons are relevant for searching these findings: (1) these patients are prone to bacterial endocarditis; (2) some of the valvular lesion may cause rapid hemodynamic abnormalities requiring surgical treatment; (3) valvular disease may act as source of thromboembolic material causing ischemic vascular lesions and (4) rheumatoid nodules can cause also complete atrioventricular block.⁹

Valvular heart lesions associated with RA is described in pathologic studies as valve nodules and leaflet fibrosis that may extend to valve rings and subvalvular apparatus, without commissures and cusps fusion and cause valve regurgitation.⁶ Rheumatic fever instead leads to commissural fusion, valve thickening, and calcification with abnormal motion of the leaflets, prominent thickening of subvalvular apparatus just below the valve and shortening of chordal structures.¹⁰

Actually, three-dimensional echocardiography has been conceived as one of the most promising methods for the diagnosis and follow-up of valvular heart disease. In particular, for mitral valve diseases, this new approach has proven to be the most unique, powerful, and convincing method for understanding the complicated anatomy and dynamism of

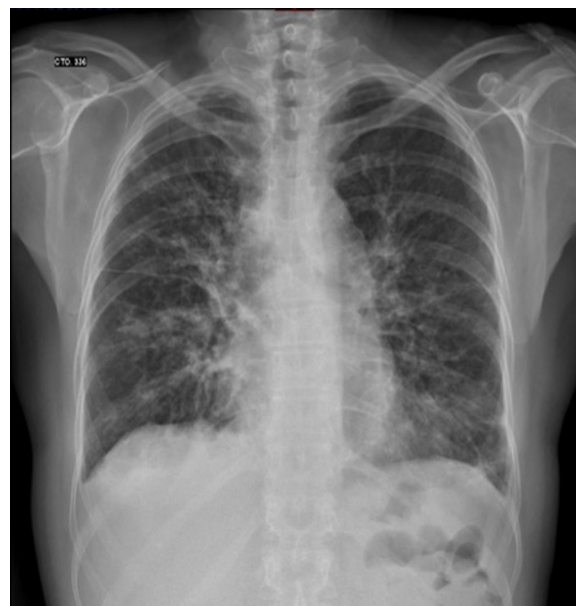

Figure 4 Chest radiograph showing cardiac silhouette of normal size and position, but with abnormal left profile and aorta unrolled. Interstitial lung bilateral thickening, reticulonodular parahilar and basal pattern and bone changes (osteopenia).

the mitral valve and also of the other cardiac valves.¹¹ This technique should be performed in RA, because the resolution of the nodules is very clear as we observed in our patient. It has been shown that untreated systole in patients with RA is an important problem and joint efforts of rheumatologists and cardiologists may help to improve the cardiovascular morbidity and mortality in RA.^{5,8}

This case highlights that RA granulomatous inflammation may cause multivalvular lesions, which is an extra-articular manifestations with poor prognosis. Our findings underscore the importance of three-dimensional echocardiographic assessment at least in clinical research when RA patients are involved.

List of abbreviations

RA rheumatoid arthritis
anti-CCP anticyclic citrullinated peptide antibody
NYHA New York Heart Association

Authors' contributions

OBG have been participated in the interpretation of the images and in the review of the literature, MES have been involved in revising critically the manuscript for important intellectual content, KVZ have been participated in the review of the literature, ELH have given final approval of the version to be published and NEZ have been involved in the conception, design, interpretation of data and in drafting the manuscript and have given final approval of the version to be published.

Funding

No grants or industrial support.

Consent

Written informed consent was obtained from the patient for publication of this Case report and any accompanying images. A copy of the written consent is available for review by the Editor-in-Chief of this journal.

Conflict of interest

The authors declare no conflict of interest.

Bibliografía

1. Voskuyl AE. The heart and cardiovascular manifestations in rheumatoid arthritis. *Rheumatology*. 2006;45:iv4–7.

2. Turesson C, Matterson EL. Management of extra-articular disease manifestations in rheumatoid arthritis. *Curr Opin Rheumatol*. 2004;16:206–11.
3. Peláez-Ballestas I, Sanin LH, Moreno-Montoya J, et al. Grupo de Estudio Epidemiológico de Enfermedades Músculo Articulares (GEEMA). Epidemiology of the rheumatic diseases in Mexico. A study of 5 regions based on the COPCORD methodology. *J Rheumatol Suppl*. 2011;86:3–8.
4. Chand EM, Freant LJ, Rubin JW. Aortic valve rheumatoid nodules producing clinical aortic regurgitation and a review of the literature. *Cardiovasc Pathol*. 1999;8:333–8.
5. Boers M, Dijkmans B, Gabriel S, et al. Making an impact on mortality in rheumatoid arthritis: targeting cardiovascular comorbidity. *Arthritis Rheum*. 2004;50:1734–9.
6. Roldan CA, DeLong C, Qualls CR, et al. Characterization of valvular heart disease in rheumatoid arthritis by transesophageal echocardiography and clinical correlates. *Am J Cardiol*. 2007;100:496–502.
7. Van Doornum S, McColl G, Wicks IP. Accelerated atherosclerosis: an extraarticular feature of rheumatoid arthritis? *Arthritis Rheum*. 2002;46:862–73.
8. Kitaz G, Banks MJ, Bacon PA. Cardiac involvement in rheumatoid disease. *Clin Med*. 2001;1:18–21.
9. Arakawa K, Yamazawa M, Morita Y, et al. Giant rheumatoid nodule causing simultaneous complete atrioventricular block and severe mitral regurgitation: a case report. *J Cardiol*. 2005;46:77–83.
10. Marijon E, Celermajer DS, Tafflet M, et al. Rheumatic heart disease screening by echocardiography. The inadequacy of World Health Organization Criteria for optimizing the diagnosis of subclinical disease. *Circulation*. 2009;120:663–8.
11. Shiota T. Role of modern 3D echocardiography in valvular heart disease. *Korean J Intern Med*. 2014;29:685–702.

Octavio Barragan-García^a, María Elena Soto^{a,b},
Karina del Valle Zamora^b, Eulo Lupi-Herrera^a,
Nilda Espinola-Zavaleta^{a,b,*}

^aABC Medical Center, I.A.P., Mexico City, Mexico

^bInstituto Nacional de Cardiología "Ignacio Chávez", Mexico City, Mexico

*Corresponding author at: Instituto Nacional de Cardiología "Ignacio Chávez", Juan Badiano N° 1, Colonia Sección XVI, Tlalpan Mexico City, Mexico. Tel.: +52 56063931. Fax: +52 55735659.

E-mail address: niesza2001@hotmail.com

(N. Espinola-Zavaleta).

<http://dx.doi.org/10.1016/j.acmx.2016.11.010>

1405-9940

© 2016 Instituto Nacional de Cardiología Ignacio Chávez. Published by Masson Doyma México S.A. This is an open access article under the CC BY-NC-ND license (<http://creativecommons.org/licenses/by-nc-nd/4.0/>).